



A Review of Aneurysmal Subarachnoid Hemorrhage Managed in Resource Challenged Setting

Ugwuanyi CU^{1*}, Anigbo AA¹, Nwaribe EE¹, Ayogu OM¹, Okpata CI¹, Salawu MM², Solanke O² and Jamgbadi SS²

¹Neurosurgery Unit, National Hospital Abuja, Nigeria

²Neuroanesthesia Unit, National Hospital Abuja, Nigeria

Abstract

Introduction: In a resource poor setting, presentation and management of aneurysmal subarachnoid hemorrhage is challenging. But experience gathered there from is worth sharing.

Aims and Objectives: To report a four years' experience in managing aneurysmal subarachnoid hemorrhage.

Methodology: Retrospective review of biodata, clinical process, management and outcome of cases. Data analyzed with simple descriptive statistics and presented accordingly.

Results: Only 27 (47%) patients were eligible. 11 males and 16 females (M:F = 0.69:1). Mean age 46.4 years (SD=10.9, Range 26 to 68). Earliest presentation 4 hours and longest 168 days (Mean 26 days, SD=53.9 days). Commonest presenting complaints were headache 23/27 (85.1%), impairment of consciousness 14/27 (51.8%), Seizure 9/27 (33%). Commonest risk factor was systemic hypertension in 18/27 (66.6%) with MABP of 115 mmHg, range 83.3 to 183, SD=26.9 mmHg. PCOM aneurysm 9/27 (33%) and ACOM aneurysm 8/27 (29.6%) were the commonest. Intraventricular hemorrhage and associated acute obstructive hydrocephalus were observed in 12/27(44.4). Commonest definitive operation was craniotomy for clipping in 15/27 (55.5%) followed by endovascular coiling in 3/27 (11.1%), Four (14.1%) rebleed and died while awaiting definitive treatment, two (7.4%) are still awaiting treatments. Complications were extradural hematoma 4/15 (26.6%), Vasospasm 3/27 (11.1%). Hemiparesis and transient aphasia were recorded in one case each. Immediate outcome was better in endovascularly coiled than surgically clipped. 1/15(6.6%) died 48 h while another (6.6%) was mRs 4 and required sustained support.

Conclusion: PCOM Aneurysm tops the list. Outsourced endovascularly treated cases recorded better immediate outcome. The figures are small but experience gathered provides substrate for future developments.

Keywords: Cerebral aneurysms; Subarachnoid hemorrhage; Surgical clipping; Coiling

OPEN ACCESS

*Correspondence:

Ugwuanyi CU, Neurosurgery Unit,
National Hospital Abuja, Nigeria, Tel:
07036842976;

E-mail: ugougwuanyi@yahoo.co.uk

Received Date: 22 Mar 2021

Accepted Date: 15 Apr 2021

Published Date: 30 Apr 2021

Citation:

Ugwuanyi CU, Anigbo AA, Nwaribe EE, Ayogu OM, Okpata CI, Salawu MM, et al. A Review of Aneurysmal Subarachnoid Hemorrhage Managed in Resource Challenged Setting. *Clin Surg.* 2021; 6: 3155.

Copyright © 2021 Ugwuanyi CU. This is an open access article distributed under the Creative Commons Attribution License, which permits unrestricted use, distribution, and reproduction in any medium, provided the original work is properly cited.

Introduction

Experience in the management of aneurysmal spontaneous SAH in Nigeria, dates back to the pioneering works of Odeku et al. [1] more than five decades ago. Based on the prevailing clinical knowledge at the time, in spite vigorous search by angiographic study of many suspected cases, he was surprised that contrary to expectation, the problem was not so prominent in comparison to figures from Europe and America. Subsequent studies did not deviate much from this. For instance, data from a South Western Nigerian stroke registry revealed that 11.3% of strokes over a two-year period were due to subarachnoid hemorrhage [2]. And, from Enugu, South East Nigeria, 22 patients were managed as subarachnoid hemorrhage representing 58% of the hemorrhagic stroke patients between the periods of 1980-1999 [3].

In Abuja, north central Nigeria, there is a concerted but unpublished effort by very few centers to match the increasing challenge of this potentially fatal disease condition. The aim of this paper is to expose the experience we have gathered in the last four years, articulate them and present in this report to hopefully add to the body of knowledge and improve practice.

Methodology

Ethical clearance was sought for and obtained from the three institutions involved in this study

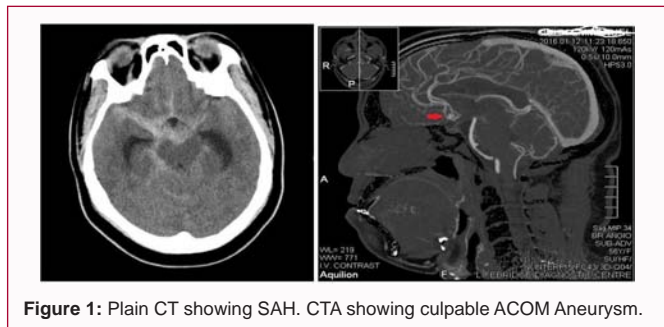

Figure 1: Plain CT showing SAH. CTA showing culpable ACOM Aneurysm.

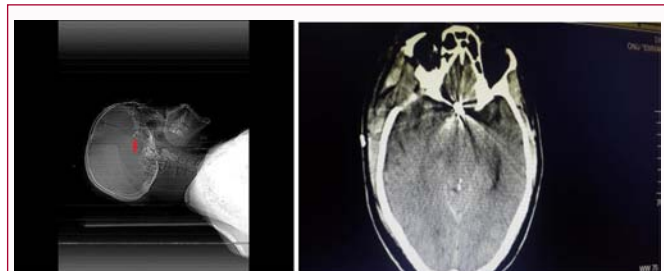

Figure 2: Plain skull X-ray and CT showing titanium aneurysm clip in place post-op.



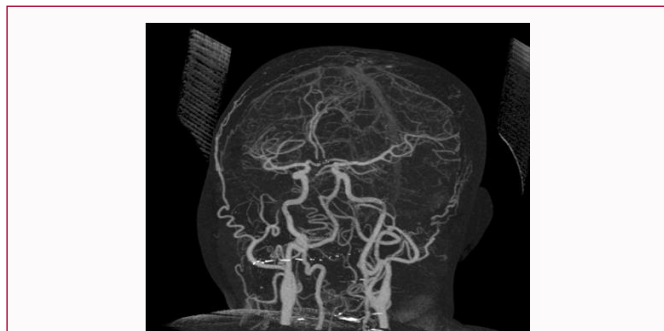

Figure 3: Post-op CTA showing satisfactory distal circulation after ACOM aneurysm clip application.

Table 1: Presenting complaints and findings.

Complaints and findings	Frequency	Percentage
Headache	23	85.1
Vomiting	8	29.6
Seizure	9	30
Impaired consciousness	14	51.8
Neck Pains	4	14.8
Oculomotor nerve Palsy	5	18.5
Optic nerve palsy	2	7.4
Hemiparesis	3	11.1

impairment of consciousness 14/27 (51.8%), seizure 9/27 (33%), vomiting 8/27 (29.6%) and others as listed in (Table 1). WFNS Grade 1 was the commonest presentation 12/27 (44%) (Table 2). The commonest observed risk factor was systemic hypertension in 18/27 (66.6%). Only one patient each had diabetes, renal disease, and retroviral disease. The average mean arterial blood pressure was 115 mmHg, range 83.3 to 183, SD=26.9 mmHg. Following relevant radiological evaluations including CT angiography, the commonly observed aneurysms were on the posterior communicating artery PCOM 9/27 (33%) and anterior communicating artery ACOM 8/27 (29.6%). Also observed were on the middle cerebral artery MCA 2/27 (7.4%), ophthalmic segment artery OSA 2/27 (7.4) and anterior choroidal AChOA 1/27 (3.8). They were multiple in 2/27 (7.4) and no aneurysm was found in 2/27 (7.4%) cases. Intraventricular hemorrhage and associated acute obstructive hydrocephalus were observed in 12/27 (44.4) requiring initial external ventricular drain EVD in 7/12 (58.3%) cases. The commonest definitive treatment modality was craniotomy for clipping of identified aneurysm in 15/27 (55.5%) followed by endovascular coiling in 3/27 (11.1%) which was usually outsourced. Whereas four (14.1%) rebleed and died while awaiting definitive treatment, five (18.5%) are still awaiting treatment for reasons mostly related to financial constraints. The initial EVD were subsequently converted to VP shunt when the drainage became clear CSF. The commonest surgical approaches were frontotemporal and pterional craniotomy dictated by the location of the aneurysm. For those who had surgery, the following complications were observed: Post-op acute extradural hematoma 4/15 (26.6%), Delayed ischemic Neurological Deficit (DNID) manifesting as dropping GCS, aphasia in 3/15(20%). Seizure was observed in one case but was adequately controlled with phenytoin, a rebleed was observed from a second aneurysm (superior hypophyseal aneurysm) which was not clipped at the time of the initial craniotomy, and this ultimately led to her demise. In one case hemiparesis caused by infarct on the anterior limb of the contralateral internal capsule was observed. There was an injury to the posterior communicating artery while dissecting and clipping the posterior communicating artery aneurysm. In another case, transient aphasia, hemiparesis and upper motor neuron facial nerve palsy was observed due to an infarct on the head of caudate caused by most probably spasm of the recurrent artery of Heubner during dissection of anterior communicating artery aneurysm. All the endovascularly coiled and treated cases were functioning optimally and reintegrated back to their work and other pre-morbid engagements, while 13/15 (86.6%) of the craniotomy/clipped were able to attain this status. 1/15 (6.6%) died 48 h post-surgery from rebleeding and another (6.6%) required sustained support for activities of daily living. Three were found to be non-aneurysmal peri-mesencephalic bleeds probably venous and responded well to neurocritical care, while two were

namely National Hospital Abuja, Federal Medical Centre Abuja and Wellington Neurosurgical Centre Abuja. Retrospective review of all cases that presented with CT confirmed aneurysmal subarachnoid hemorrhage from Jan 2016 to Jan 2020 was conducted. Those with typical history of SAH, but unable to conduct these investigations were excluded. The Biodata, clinical process (admitting neurology, Grading, CTA findings, Surgical treatment, endovascular treatment, complications of treatment), post op CT/CTA (Figure 2, 3) and outcome were reviewed. Data generated were analyzed with simple descriptive statistics and presented accordingly.

Results

27(47%) patients who presented to our services in Abuja, North Central Nigeria during the study period were recruited for this study. Our neurovascular services provide coverage for three tertiary institutions including National Hospital Abuja, Federal Medical Centre Abuja and Wellington Neurosurgery Centre Abuja. There were 11 males and 16 females (M:F = 0.69:1). The youngest patient was 26 years, the oldest was 68 years, mean age was 46.4 years (SD=10.9). The shortest time to presentation was 4 h; longest time to presentation was 168 days (Mean 26 days, SD 53.9 days). The commonest presenting complaints were headache 23/27 (85.1%),

confirmed aneurysmal bleeds but severely economically constrained to fund their planned surgical clipping since more than a year.

Discussion

Only 27(47%) cases who presented to our services during the four years study period were sampled. The rest 53%, although presented with typical symptoms, and had initial diagnostic non-contrasted CT but unable to proceed with CT Angio or indeed any further treatments, were not eligible for recruitment. It is also not possible that all the cases of SAH presented to our services as some could have made it elsewhere or even died before reaching hospital. Therefore, the numbers as observed in our series over this four-year period most probably does not represent the actual prevalence in this environment. This account is only for those eligible for this study. The potentially fatal nature of this condition has been captured in previous reports that up to 15% die before reaching medical care, with an overall 14 days mortality of up to 50% in some series [4]. The lack of any decent insurance policy and heavy dependence on out-of-pocket payments and ‘family insurance’ for services are major factors that limit access to care. It is expected that more of these conditions may be detected with improved registration of deaths and with more rigid policy on autopsy and notation of causes of death, particularly in young adults, in Nigeria. This dream was already put in place by the man considered as the father of Nigerian Neurosurgery Latunde Odeku since 1968 [1].

This study showed that both sexes were fairly represented but with a slight preponderance towards the female sex (M:F = 0.69:1) which is also in keeping with previous studies [5]. Although it was observed in the young as low as 26 years of age in this study it was by far commoner from the 4th decade of life with an average age incidence of 46 years. This is also in agreement with other related findings that incident of SAH increases with age with an average onset after 50 years [6].

The delayed time to presentation (Mean 26 days, SD 53.9 days) in this study portrays poor response to initial management of this fatal disease condition in our environment. Delay in presentation and its relationship to poor outcome was already reported in previous and similar studies in this environment [1-3]. The reasons for delayed presentation are myriad but the recurring factor remains difficulty accessing decent neurosurgical services and poor understanding of the disease by the primary admitting hospital who often refer them at later stages when they deteriorate roundly. The most important complication of late presentation is re-bleeding from an untreated/unsecured ruptured aneurysm. It has been reported that the maximal frequency of rebleeding is in the first day (4% to 13%) [7] and it has also been reported that up to 20% rebleed within the first two weeks and 50% within the first six months [8]. Therefore, the often-late presentation in our environment encourages rebleeding and poor outcome.

Headache often described as sudden and ‘worse ever’ remains the most consistent of all the presenting symptoms (85%) in this study as shown in Table 1, but may be up to 97% in some other series. This headache is often associated with coma due to increased intracranial pressure, and damage to brain tissue from expanding intracerebral hemorrhage, acute obstructive hydrocephalus from intraventricular bleed, seizures and also impairment of cerebral perfusion pressure [9]. Focal neurological deficits including hemiparesis, optic nerve and oculomotor nerve palsies were also observed. Optic nerve

Table 2: WFNS grading.

WFNS Grade	GCS	Focal deficits	Frequency	Percentage
I	15	nil	12	44
Ia	15	nil	2	7.4
II	13-14	Hemiparesis, III palsy	6	22.2
III	13-14	± above	2	7.4
IV	7-12	± above	1	3.7
V	3-6	± above	4	14.8
Total			27	100

Table 3: CTA/Aneurysm by location.

Aneurysm by location	Frequency	Percentage
PCOM	9	33.3
ACOM	8	29.6
MCA	2	7.4
OSA	2	7.4
Acho A	1	3.7
Multiple	2	7.4
Non- Aneurysmal bleed	3	7.4

palsy was particularly observed in the case of ophthalmic segment aneurysm due to the close proximity in the optic canal. It manifested as ipsilateral complete blindness. Oculomotor palsy was found in the case of a posterior communicating artery aneurysm due to pressure on the adjacent oculomotor nerve. It manifested as ipsilateral ptosis, mydriasis and impaired extraocular muscles except the lateral rectus and superior oblique. Hemiparesis was due to acute hematoma dissecting into the brain parenchyma from a subarachnoid bleed and manifests as contralateral weakness.

In agreement with other studies [10], commonest observed risk factor was systemic hypertension in 66.6% of cases with an average mean arterial blood pressure of 115 mmHg, range 83.3 to 183, SD=26.9 mmHg. The observation also of diabetes, renal disease, and retroviral disease in a few cases were of uncertain link to the SAH. Chronic hypertension is known to cause endothelial injury, occlusion of the vasa vasorum, and disruption of the synthesis of collagen and elastin. These structural changes could initiate a focal weakening in the arterial wall with resultant bulging characteristic of aneurysms especially the saccular type [11].

Following initial plain CT revealing a sub arachnoid bleed (Figure 1), all patients had CT angiography which revealed the culpable vessels/aneurysms as detailed in Table 3. In the absence of digital subtraction angiography (‘gold standard’), CT angiography has become the only available tool for investigating and treating neurovascular problems in our environment. In spite of its limitations, many centers have shown good results with CTA detecting up to 97% aneurysms [12]. In situations of multiple aneurysms, it also has the capacity of differentiating the one that bled from others. Aside providing also a 3D image of neurovascular structures, CTA also demonstrates vital relationships to bony structures on the skull base which is useful for surgical planning. Table 3 confirms that posterior communicating aneurysm was the commonest (33.3%) but closely followed by anterior communicating artery aneurysm (29.6%). It also shows that nearly 93% of the aneurysmal SAH in this environment were situated on the anterior circulation. Our finding was in agreement with a similar study from East/Central Africa which demonstrated that posterior communicating artery was the most affected (35.7%), followed by the

Table 4: Definitive treatment.

Modality	Frequency	Percentage
Craniotomy for clipping	15	55.5
Endovascular coiling	3	11.1
Awaiting aneurysm treatment	2	7.4
Non-aneurysmal bleed- conservative treatment given	3	11.1
Died before treatment	4	14.1
Total	27	100

Table 5: Outcome of aneurysm treatment.

Modality of Treatment	Freq (%age)	Modified Rankin score (mRs)
Endovascular treatment	3 (11.1%)	0
Surgical clipping -full recovery	13 (48.1)	0
Surgical clipping- non full recovery	1	4
Surgical clipping - death	1	-
Awaiting surgical clipping	2	0
Non aneurysmal treated non-operatively	3	0
Unsecured aneurysm - Died before surgical clipping	4	-

anterior communicating artery (26.8%), while the posterior cerebral artery was the least affected (2%) [13]. In some other studies especially from Caucasian background, the Anterior Communicating Artery (ACOM) was found to be clearly in the lead with 34% but closely followed by MCA and the PCOM [14]. Other rarer types including ophthalmic segment, superior hypophyseal and anterior choroidal aneurysms though rare were also identified. Of particular note were those where no identifiable aneurysm was seen after repeat CTA, suggesting a non-aneurysmal, prepontine, perimesencephalic venous bleed. Both cases responded well to conservative treatments.

Table 2 revealed that most of the treated cases (>80%) were good grade (WFNS III and above). This was because they presented way beyond the acute phase and were in much stable condition. Due to the absence of endovascular embolization services presently, majority of the patients 15/27 (55%) underwent open craniotomy and clipping of aneurysm. A few, 3/15 (11%) who had endovascular treatment were able to afford the huge logistics of outsourcing treatment overseas. But it is important to note that they were first stabilized by initial treatments until they were reasonably fit to embark on such. This underscores the need to continue the push towards evolving our practice towards providing endovascular treatment options as well. In spite of its much-debated methodological flaws, International Subarachnoid Aneurysm Trial (ISAT) [15] contributed a lot to the current evidence base for decision making, patient counseling and consent taking in treating aneurysmal SAH. Whereas 23.5% of 1063 patients allocated to endovascular treatment were dead or dependent at 1 year, it was up to 30.9% in the microsurgical arm, making a significant absolute risk reduction of 7.4% (95% CI 3.6-11.2, $p=0.0001$). This early survival advantage was maintained for up to 7 years and was considered significant (log rank $p=0.03$). The risk of epilepsy was substantially lower in patients allocated to endovascular treatment, but the risk of late rebleeding was higher. Therefore, although morbidity seems higher in microsurgical arm it clearly provides a more secure aneurysm neck and lowers the rate of re-bleeding. Other RCT studies such as the Barrow Ruptured Aneurysm (BRAT) Trial [16] adopted a stricter recruitment guideline which was considered all-inclusive without cherry picking and was able to

prove that there was no statistically significant difference in modified Rankin Score (mRs) in the two arms but clearly favored microsurgery in terms of complete aneurysm obliteration at six years follow up especially for anterior circulation aneurysms. Based on the forgoing evidences, we were convinced that despite the endovascular treatment limitations in our environment, the available microsurgical treatment was safe reasonably dependable and was freely deployed. There was also no attempt to discourage any from seeking endovascular treatments overseas if they so desired. It is rather unfortunate that the lack of articulated insurance policy may have contributed to avoidable mortality and morbidity as four (14.1%) rebleed and died while waiting to gather funds and logistics for surgery. And presently two are still waiting funding for surgery with no clear hope in sight.

The surgical strategies deployed in managing intracranial aneurysms ranged from simple damage control procedure (emergency insertion of External Ventricular Drain - EVD) to a more elaborate craniotomy for microsurgical clipping. EVD was indicated in 7/27 (25%) cases in this study to address the emerging issue of acute obstructive hydrocephalus consequent upon intraventricular extension of the subarachnoid bleed. It has been reported that severity of aneurysmal IVH is a strong contributor to initial severity and early complications of SAH [17]. It was also reported that large aneurysms, especially located in the anterior cerebral artery, are at particular risk of severe IVH and acute obstructive hydrocephalus [17]. Acute hydrocephalus worsens the already raised intracranial pressure with accelerated drop in GCS and instability in cardiorespiratory functions. This can prove potentially fatal if not quickly arrested. An initial EVD helps to arrest this descent, stabilize the patient and buy reasonable time to address the ruptured aneurysm. It is interesting to note that only three out of the seven initially treated with EVD, required long term CSF diversion *via* a VP shunt and the rest four were weaned off EVD successfully. Further CTA, confirmed the aneurysm site, size and numbers to dictate surgical planning.

For a successful microsurgical treatment of intracranial aneurysms, aside the surgical expertise, certain equipment is mandatory including neurosurgical operating microscope, power drills, electrocautery bipolar system, suction machines, Rhoton's micro-instruments and neurocritical care and radiology backup. Microsurgical approaches are unique for each type and location of the aneurysm but certain general principles for safe microdissection apply. Hypotensive anesthesia, appropriate head position and fixation, judicious and careful brain retraction in a reasonably well relaxed brain, use of temporary clips when necessary, proper dissection of aneurysm neck, sound understanding of anatomy of aneurysm anatomy pre and post-dissection of the neck and of course proper placement of permanent clips in order to avoid compromise of any important vessels especially the perforators. In particular we have found brain relaxation key to a successful microdissection and minimal post op morbidity. The strategies adopted were sound anesthesia (sedation, with adequate ventilation and permissible hypotension), CSF drainage *via* lumbar drain, EVD insertion or intra-op drainage of CSF from basal cisterns and other adjacent cisterns. In one case evacuation of associated ICH was done to achieve same.

Anesthesia is key to a successful brain aneurysm repair and involves permissible hypotension and avoidance of blood pressure fluctuation. This involves suppression of laryngopressor response during endotracheal intubation, deepening analgesia during head fixation with Mayfield pins and also during skin incision and initial

scalp dissection. Injection of local anesthetic at the Mayfield pin site and skin incision will avoid pain, thus reduce BP swings. It is also important to prevent cerebral ischemia by the ensuring of cerebral perfusion pressure at or above 70 mmHg during the microdissection, brain retraction or clip application [18]. Aside surgical measures to achieve brain relaxation such as CSF drainage, anesthesia provides a key role by a combined use of propofol for maintenance, mannitol (0.5 mg/kg to 1 mg/kg) administered before dural opening, isoflurane above 1 minimum alveolar concentration to also improve perfusion. Triple H therapy aimed at hypertension, hypervolemia and hemodilution has also been advocated to ensure smooth cerebral blood flow during and after aneurysm repair 19 but some consider it controversial. Communication between the surgical and anesthesia team is sustained all through the procedure and emerging issues are addressed with dispatch. Continuous multimodality monitoring includes but not limited to invasive BP monitoring, central venous pressure, capnography, urine output. Early and smooth emergence is proposed by some anesthetists in order to detect early and reversible complications of surgery [19]. But in our environment, there is a tendency to keep patients sedated and ventilated for at least 24 h post-op before weaning and extubation.

PCOM artery aneurysm is the commonest encountered in this study, accounting for 33.3%. This is at variance with some other studies where it accounts for 15% to 25% of all intracranial aneurysm [20]. Commonly it arises at junction of Internal Carotid (IC) and Posterior Communicating Artery (PCoA). According to the ISUIA study, PCoA aneurysm share natural history similar to other posterior circulation aneurysms in terms of higher five years cumulative risk of rupture (<7 mm (2.5%), 7 mm to 12 mm (14.5%), 13 mm to 24 mm (18.4%), >25 mm (50%)), compared to anterior circulation aneurysms [21]. So, this study is rather in line with ISUIA study in terms of frequency of rupture as observed. The head is positioned and fixed on Mayfield pins such that the trajectory of microdissection remains perpendicular to the neck and dome of the aneurysm. Pterional craniotomy is usually preferred and lesser sphenoid wing is drilled down towards the anterior clinoid process. This maneuver often creates unprecedented room that helps to minimize brain retraction. Following durotomy, most of the microdissection happens in the subarachnoid space. For PCOM aneurysm the key interest is to open the internal carotid and chiasmatic cisterns, to let out CSF and further relax the brain and most importantly to gain confidence of proximal parent artery control. Minimal brain retraction is done more on the frontal lobe than the temporal in order to prevent premature rupture of the often laterally pointing aneurysmal dome. For the PCOM aneurysms, it has not become necessary to perform any anterior clinoidectomy in order to gain proximal purchase on the ICA because we almost always observed enough visual length and distance from the clinoidal segment of ICA to the neck of the aneurysm. In a related study with larger numbers though, a Korean group reported that only 6 out of 94 cases of PCOM aneurysm required anterior clinoidectomy [22]. So that's rather lowish even in larger studies. It is mandatory to dissect the neck of the PCOM aneurysm off both the anterior choroidal artery and the posterior communicating artery and pack them off with gel foam to aid safe application of the suitably selected clip configuration-straight, bayoneted or curved depending on the anatomy of the aneurysm. A cross check is mandatory to ensure; only the intended aneurysm neck is clipped. The dome is then confidently aspirated and collapsed to improve visualization of the structures underneath and lateral especially the oculomotor nerve, and anterior

choroidal and the rest of the posterior communicating artery. Meticulous hemostasis and water tight dural closure is achieved, bone flap replaced and wound closed in layers. For the lone case of anterior choroidal artery aneurysm, it was basically the same approach for the PCOM aneurysm.

For the ACOM aneurysms, the approach is dictated by the size, morphology, associated ICH and direction of the aneurysm neck based on a thorough study of the 3D CTA. Commonly we adopt a more frontal fronto-temporal craniotomy. Extradural drill flattening of sphenoid wing and durotomy similar to above. But the main subarachnoid microdissection focuses on the internal carotid and chiasmatic cisterns. Whereas the ipsilateral ICA provides some proximal control, the aim is to expose the ICA terminus, both A1s, A2s and of course the ACOM. Exposure of these vessels improve the confidence of proximal control and can be enhanced by evacuation of any associated hematoma, rectus gyrectomy and opening of lamina terminalis to leak more CSF if required to further relax the brain. The clip is carefully selected and applied but avoiding all perforators and parent vessels especially the recurrent artery of Heubner which is often seen running parallel to the A1. Following successful clip application, the dome is punctured and deflated to further remove pressure on adjacent structures.

Craniotomy access for the MCA aneurysm is essentially same as above but more of temporal craniotomy access. The sub-arachnoid space microdissection focuses on the splitting the Sylvian fissure assisted by gentle medial temporal lobe and frontal lobe retraction with not as much fear of premature rupture as in PCOM aneurysmal dissection. It is standard in our procedure to first dissect the proximal ICA for proximal control and gradually work towards the terminus. Splitting the Sylvian fissure is commenced from the limen insula and with the aid of frontal and temporal lobe retraction; the whole length of M1 and M2 is exposed in accordance with the dictates of the aneurysm location. Both cases in this series were situated on the M2. The perforating lenticulostriate artery as well as the bifurcating or trifurcating branches of the M2 terminus are carefully dissected off the neck of the aneurysm before application of appropriately selected clip is done. As usual the dome of the aneurysm is aspirated and deflated.

For the two cases of ophthalmic artery aneurysm initial dissection started from securing control by exposure of the ICA in the neck. Craniotomy access was basically *via* pterional but both extradural and intradural clinoidectomy were elaborate in order to gain better access to the relevant surgical anatomy. It is indeed the most difficult amongst this series because it was only possible to apply clip on one while the other was wrapped with a chunk of muscle harvested from temporalis as the best that can be achieved.

It was rather an unfortunate situation for one of the cases of multiple aneurysms which was diagnosed in retrospect as he rebled from the second initially undetected aneurysm (superior hypophyseal) after the initial surgery secured ACOM aneurysm that first bleed. The second case was referred for endovascular treatment of the second aneurysm on the ACOM after successfully clipping the PCOM aneurysm. It is traditional to ventilate all overnight and get a check CTA immediately upon weaning from sedation and ventilatory support. Following complete cessation of sedation, GCS and neurology in both upper and lower limbs are fully assessed and documented. 3D CTA also provides easy assessment of distal flow. All this information is vital for further decision making.

The most important surgical complication in this series is one case of intra-operative rupture representing 6.6%. It was experienced during PCOM aneurysm repair. The application of both temporary and permanent clips in a panic mode, though helped to arrest the situation resulted in significant vascular compromise with a resultant post-op hemiparesis due to CT confirmed infarct on the anterior limb of internal capsule. Reported rates of intra-operative rupture of aneurysm range from 18% to 36% in pre-microscopic era [23] to 40% in recent studies [24]. It has also been reported that morbidity and mortality increase to 30% to 35% following this incident compared less than 10% when there is no intra-operative rupture [25] for unclear reasons because less is expected in the post-microscopic era. Rupture has been reported during initial exposure, dissection of aneurysm or during clip application but most occur during aneurysm dissection [26]. Therefore, due diligence is concentrated during those identified stages of the operation in order to reduced and possibly eliminate this unpleasant complication. Similarly, one of the patients with ACOM aneurysm suffered transient aphasia and hemiparesis due to compromise of the ipsilateral Heubner as evidenced by infarct on the head of caudate on post op scan. Delayed Ischemic Neurological Deficits (DNID) which was observed in three post op patients resolved completely with adequate hydration and blood pressure managements in line with the triple H therapy protocol. Symptomatic vasospasm can occur in both surgically clipped aneurysms (48%) as well as those treated endovascularly (43%) but seems higher in the former and supported by studies by Li et al. [27]. Post-op extradural hematoma requiring surgical evacuation was observed in 4/15 (26%) but no additional morbidity consequent upon this setback was recorded. Grandmal Seizure was recorded in one case (6.6%) but responded well to standard loading and maintenance dose of phenytoin. In general seizure complication is not unusual but the incidence is quite low approximately 2% in both treatment arms but slightly more in the surgical clipping [28].

In terms of outcome (Table 5), it is interesting to report that the two cases who still harbor unsecured aneurysms are still fully functional independently and compliant with clinic follow up till date. There have been no further incidences. Unfortunately, two confirmed cases are still awaiting surgery up to one year after diagnosis due to financial constraints but remain in a sound functional status. This is of major concern because their aneurysms remain unsecured and the socioeconomic situation remains same with absolutely no insurance policy to support. For sure, an unsecured aneurysm that has previously bled remains a high risk and uncertain when the rebleed may happen. There is however some evidence that overall, 15% to 20% rebleed within 14 days, 50% within 6 months, and thereafter the risk drops to 3% per year with mortality of 2% per year [29]. Perhaps the mature gliotic and scar tissue around the aneurysm dome have strengthened the previous weak point of the aneurysm to withstand blood pressure fluctuations. It is also pertinent to note that blood pressure management have remained satisfactory all through their checkup periods. The high cost of brain aneurysm surgery and the complete lack of any reasonable insurance policy make it almost impossible for poor patients to access needed care. In complicity with human and material resource limitations, this situation has tremendously affected the development and expansion of neurovascular services in this environment. Therefore, solving this hydra headed problem will definitely require a multi-faceted approach with a common denominator in funds. 86.6% of the surgical clipped cases returned to full independent function whereas all three endovascular treated cases

remain stable and have recorded consistent MRS zero and therefore able to return to their normal activities and work. It is also important to report that aside clinical stability, radiological checks with MRA have not revealed any recurrence in previously treated aneurysm or development of new aneurysms up to two years follow up. Since the introduction of endovascular treatment of cerebral aneurysms, there have been controversies over the superiority of either arm but the ISAT and BRAT studies as outlined above have been at the fore front of providing the necessary evidence to guide treatment decision analysis and outcome. The key factor is that treatment choice is guided by the realistic availability of resources. For instance, in our practice, only open craniotomy for clipping is available at the moment and that explains the much higher number of surgical vs. endovascular treated patients in this series. Only the few with capacity to surmount the much higher financial forces of overseas treatment, had endovascular treatment. Perhaps in the future this trend may change with the evolution of endovascular capacity locally.

Conclusion

There is an emerging neurovascular surgery practice in Abuja North central Nigeria but the figures presented in this report is rather not representative. This is because the practice environment is far from enabled and many cases disenfranchised. For now PCOM Aneurysm tops the list but it is a work in progress. However, this study has demonstrated sheer determination by the authors with right attitude and culture laced with profound experience gathered in the past four years, to work around the current constraints and improve the outlook in the near future. There is therefore a high potential to achieve more in a better enabled environment to help more deserving patients.

References

- Odeku EL. Intracranial vascular anomalies in Nigerians. *J Natl Med Assoc.* 1968;60(3):173-80.
- Osuntokun BO, Bademosi O, Akinkugbe OO, Oyediran AB, Carlisle R. Incidence of stroke in an African city: Results from the stroke registry at Ibadan, Nigeria, 1973-1975. *Stroke.* 1979;10(2):205-7.
- Onwuekwe IO, Nwabueze AC, Nwabueze AC, Aguwa EA. The Challenge of subarachnoid hemorrhage in a regional teaching hospital in Nigeria. *J College Med.* 2008;13(1):13-17.
- Sarti C, Tuomilehto J, Salomaa V, Sivenius J, Kaarsalo E, Narva EV, et al. Epidemiology of subarachnoid hemorrhage in Finland from 1983-1985. *Stroke.* 1991;22:848-53.
- de Rooij NK, Linn FH, van der Plas JA, Algra A, Rinkel GJ. Incidence of subarachnoid hemorrhage: A systematic review with emphasis on region, age, gender and time trends. *J Neurol Neurosurg Psychiatry.* 2007;78:1365-72.
- Shea AM, Reed SD, Curtis LH, Alexander MJ, Villani JJ, Schulman KA. Characteristics of non-traumatic Sub arachnoid hemorrhage in the United States in 2003. *Neurosurgery.* 2007;61:1131-7; discussion 1137-8.
- Kassel NF, Turner JC. Aneurysmal rebleeding: A preliminary report from the co-operative aneurysm study. *Neurosurgery.* 1983;13(5):479-81.
- Winn HR, Richardson AE, Jane JA. The long term prognosis in untreated cerebral aneurysm. The incidence of late hemorrhage in cerebral aneurysms: A ten-year evaluation of 364 patients. *Ann Neurol.* 1997;1(4):358-70.
- Ogilvy CS, Rordorf G, Bederson JB. In: Mechanisms and treatment of coma after subarachnoid hemorrhage: Pathophysiology and management. Park Ridge, IL: American Association of Neurological Surgeons; 1997:157-171.
- Wirth FP. Surgical treatment of incidental intracranial aneurysms. *Clin*

- Neurosurgery. 1986;33:125-35.
11. Inci S, Spetzler RF. Intracranial aneurysms and arterial hypertension: A review and hypothesis. *Surg Neurol.* 2000;53(6):530-40.
 12. Hoh BL, Cheung AC, Rabinov JD, Pryor JC, Carter BS, Ogilvy CS. Results of prospective protocol of computed tomographic angiography in place of catheter angiography as the only diagnostic and pre-treatment planning study for cerebral aneurysms by a combined neurovascular team. *Neurosurgery.* 2004;54(6):1329-40.
 13. Julius AO, Beda OO, Justus K, Simeon RS, Johnstone MM. Intracranial aneurysms in an African Country. *Neurol India.* 2009;57(5):613-6.
 14. Robert L. Dodd, Gary K. Steinberg, in *Encyclopedia of the neurological sciences.* Michael Aminoff Robert Daroff; Academic Press; 2003.
 15. Molyneux AJ, Kerr RS, Yu LM, Clarke M, Sneade M, Yarnold JA, et al. International Subarachnoid Aneurysm Trial (ISAT) Collaborative Group. International subarachnoid aneurysm trial (ISAT) of neurosurgical clipping versus endovascular coiling in 2143 patients with ruptured intracranial aneurysms: A randomised comparison of effects on survival, dependency, seizures, rebleeding, subgroups, and aneurysm occlusion. *Lancet.* 2005;366(9488):809-17.
 16. Spetzler RF, McDougall CG, Zabramski JM, Albuquerque FC, Hills NK, Russin JJ, et al. The barrow ruptured aneurysm trial: 6-year results. *J Neurosurg.* 2015;123(3):609-17.
 17. Daurkwah Oppong M, Gembruch O, Herten A, Frantsev R, Chihi M, Dammann P, et al. Intraventricular hemorrhage caused by subarachnoid hemorrhage: Does the severity matter? *World Neurosurg.* 2018;111:e693-e702.
 18. Mylene L, Adrian WG. *Rev Columbia of Anesthesiology.* 2015;43(Suppl 1):45-51. *Rev Columbia.*
 19. Elsayed MD, Anthony SW, Ehab F. Anesthetic Management of patients with intracranial aneurysms. *Ochsner J.* 2014;14(3):418-25.
 20. Morita A, Kirino T, Hashi K, Aoki N, Fukuhara S, Hashimoto N, et al. The natural course of unruptured cerebral aneurysms in a Japanese cohort. *N Engl J Med.* 2012;366(26):2474-82.
 21. Wiebers DO, Whisnant JP, Huston J III, Meissner I, Brown RD Jr, Piepgras DG, et al. Unruptured intracranial aneurysms: Natural history, clinical outcome, and risks of surgical and endovascular treatment. *Lancet.* 2003;362(9378):103-10.
 22. Park SK, Shin YS, Lim YC, Chung J. Preoperative predictive value of the necessity for anterior clinoidectomy in posterior communicating artery aneurysm clipping. *Neurosurgery.* 2009;65(2):281-5.
 23. Graf CJ, Nibbelink DW, Sahs AL. In: *Randomized treatment study: Intracranial surgery. Aneurysmal subarachnoid hemorrhage. Report of the co-operative study.* Baltimore: Urban and Schwarzenburg; 1981:145-202.
 24. Pertusiet B, Pia HW, Langmaid C. In: *Intraoperative aneurysmal rupture and reduction by coagulation of the sac. Cerebral aneurysms-advances in diagnosis and therapy.* Berlin: Springer-Verlag; 1979.
 25. Schramm J, Cedzich C. Outcome and management of intraoperative rupture of aneurysm. *Surg Neurol.* 1993;40(1):26-30.
 26. Batjer H, Samson DS. Management of intraoperative aneurysm rupture. *Clin Neurosurg.* 1988;36:275-88.
 27. Li H, Pan R, Wang H, Rong X, Yin Z, Milgrom DP, et al. Clipping vs. coiling for ruptured intracranial aneurysm: A systematic review and meta-analysis. *Stroke.* 2013;44(1):29-37.
 28. Lanzino G, D'Urso PL, Suarez J. Seizures and anticonvulsants after aneurysmal subarachnoid hemorrhage. *Neurocrit Care.* 2011;15(2):247-56.
 29. Winn HR, Richardson AE, Jane JA. The long term prognosis in untreated cerebral aneurysms. The incidence of late hemorrhages in cerebral aneurysms: A 10 year evaluation of 364 patients. *Ann Neurol.* 1977;1(4):358-70.